



Experience Anatomy

WHERE EDUCATION MEETS APPLICATION

Sample

Digestive System

Table of Contents

Page 3 - Anterior Liver

Page 4 – Inferior Liver

Page 5 - Porta Hepatis & Gall
Bladder

Page 6 - Superior Liver

Page 7 - Anterior Liver - Cirrhosis

Page 8 – Inferior Liver - Cirrhosis

Page 9 - Porta Hepatis - Cirrhosis

Page 10 - Anterior Stomach

Page 11 - Anterior Stomach
Vasculature

Page 12 - Anterior Pancreas

Page 13 - Arteries

Page 14 - Veins

Page 15 - Ducts

Page 16 - Posterior Pancreas

Page 17 - Jejunum

Page 18 – Jejunum

Vasculature

Page 19 - Large Intestine 1

Page 20 - Large Intestine 2

Page 21 - Large Intestine 3

Anterior Liver

Coronary Ligament

Right
Triangular
Ligament

Left
Triangular
Ligament

Right Lobe

Falciform
Ligament

Left Lobe

Gallbladder

Quadrante Lobe

Round Ligament (Ligamentum teres)

Sample

Anterior Stomach



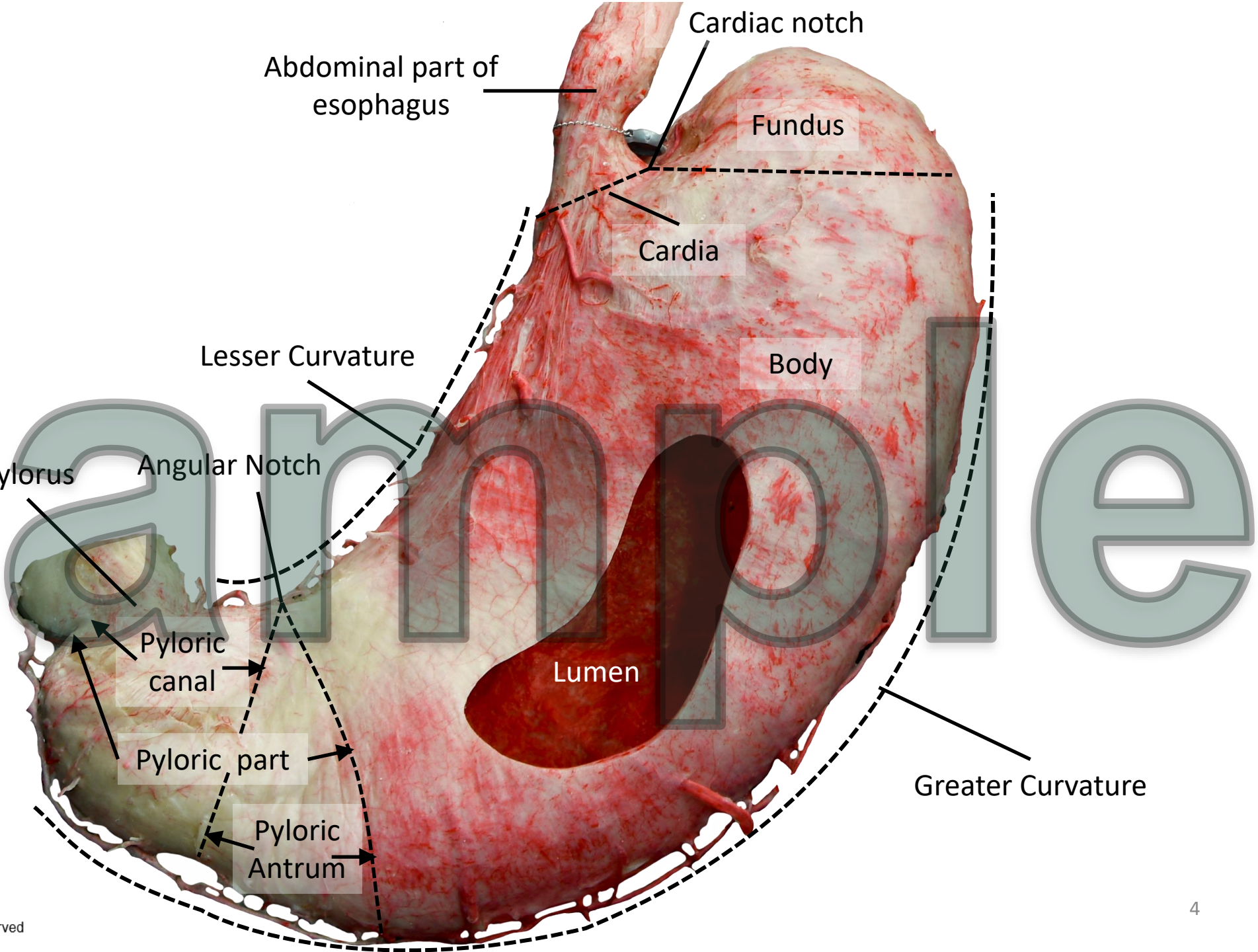

Anterior Pancreas



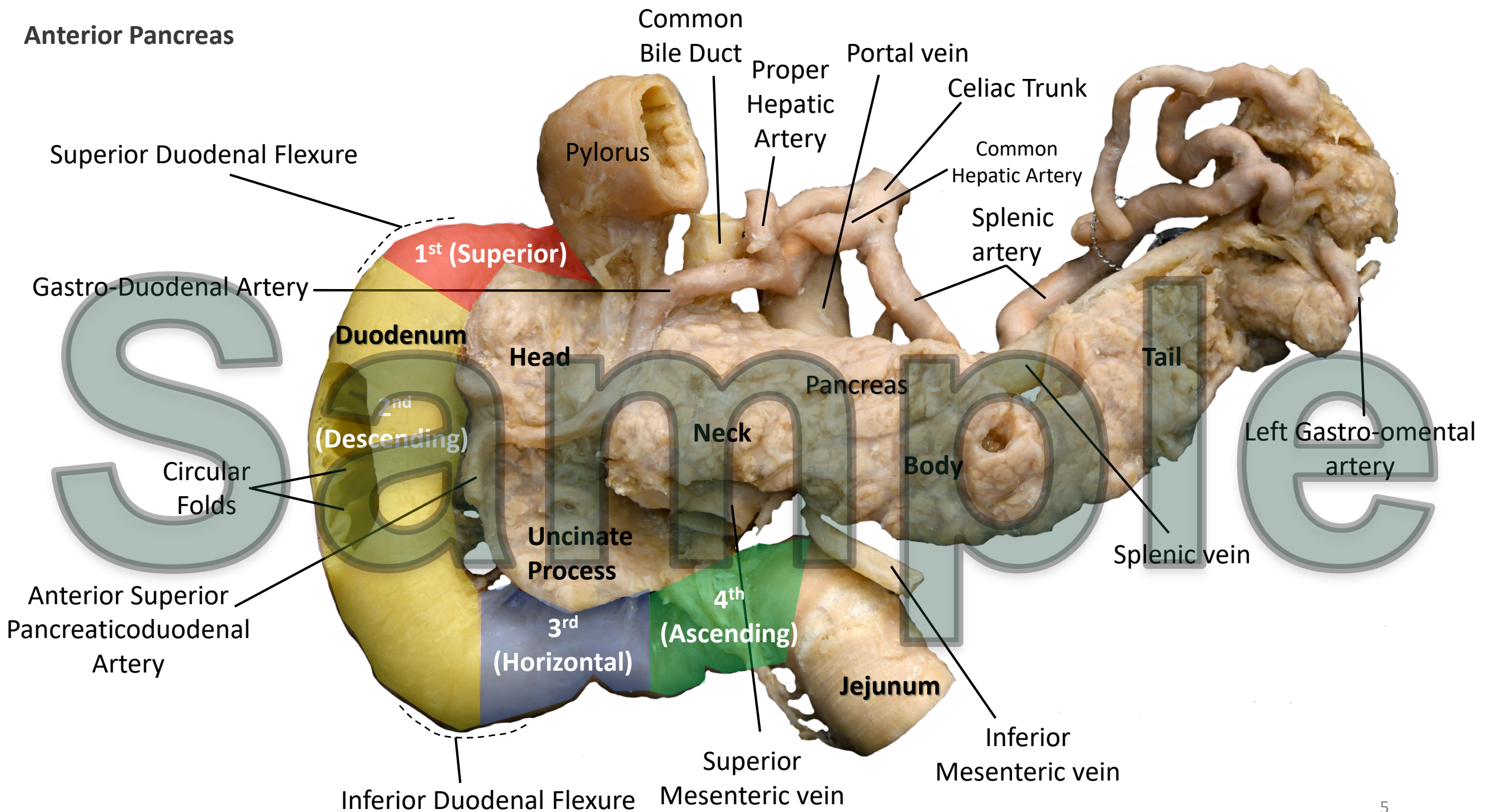

Small Intestine / Jejunum



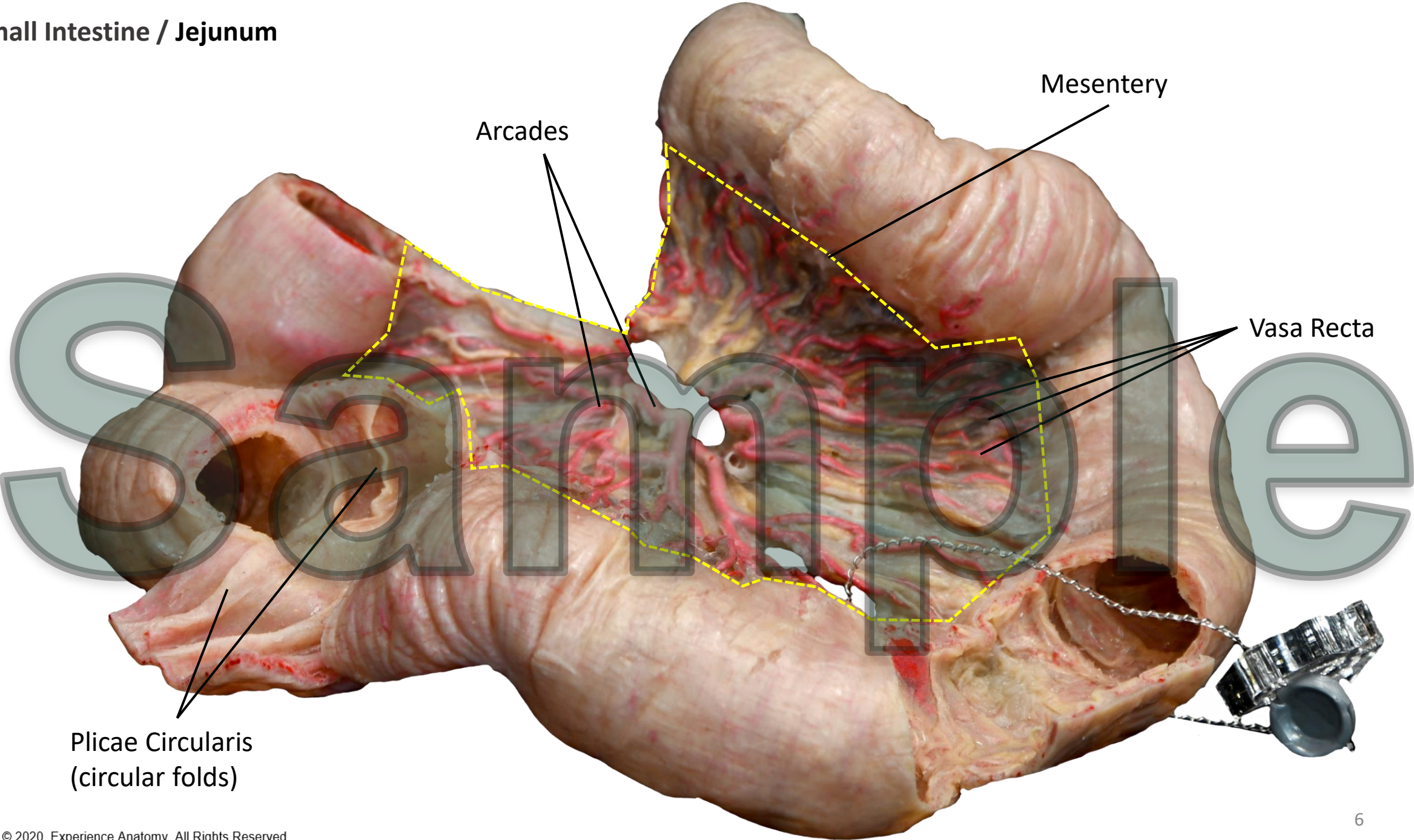

Large Intestine (Colon)

