



Experience Anatomy

WHERE EDUCATION MEETS APPLICATION

Sample *Musculoskeletal System*

Table of Contents

Page 3 - Anterior Knee

Page 4 - Posterior Knee

Page 5 - Lateral Knee

Page 6 - Transverse Section Knee

Page 7 - Anterior Shoulder 1

Page 8 - Anterior Shoulder 2

Page 9 - Posterior Shoulder 1

Page 10 - Posterior Shoulder 2

Page 11 - Dorsum of Hand

Page 12 - Medial and Lateral Hand

Page 13 – Palmer Hand

Page 14 - Anterior & Posterior Shoulder Joint

Page 15 - Glenohumeral Joint

Page 16 - Femur Osteology

Page 17 - Femur Internal Structure

*****Sample does not include all pages provided in the full identification guide**

Anterior Knee



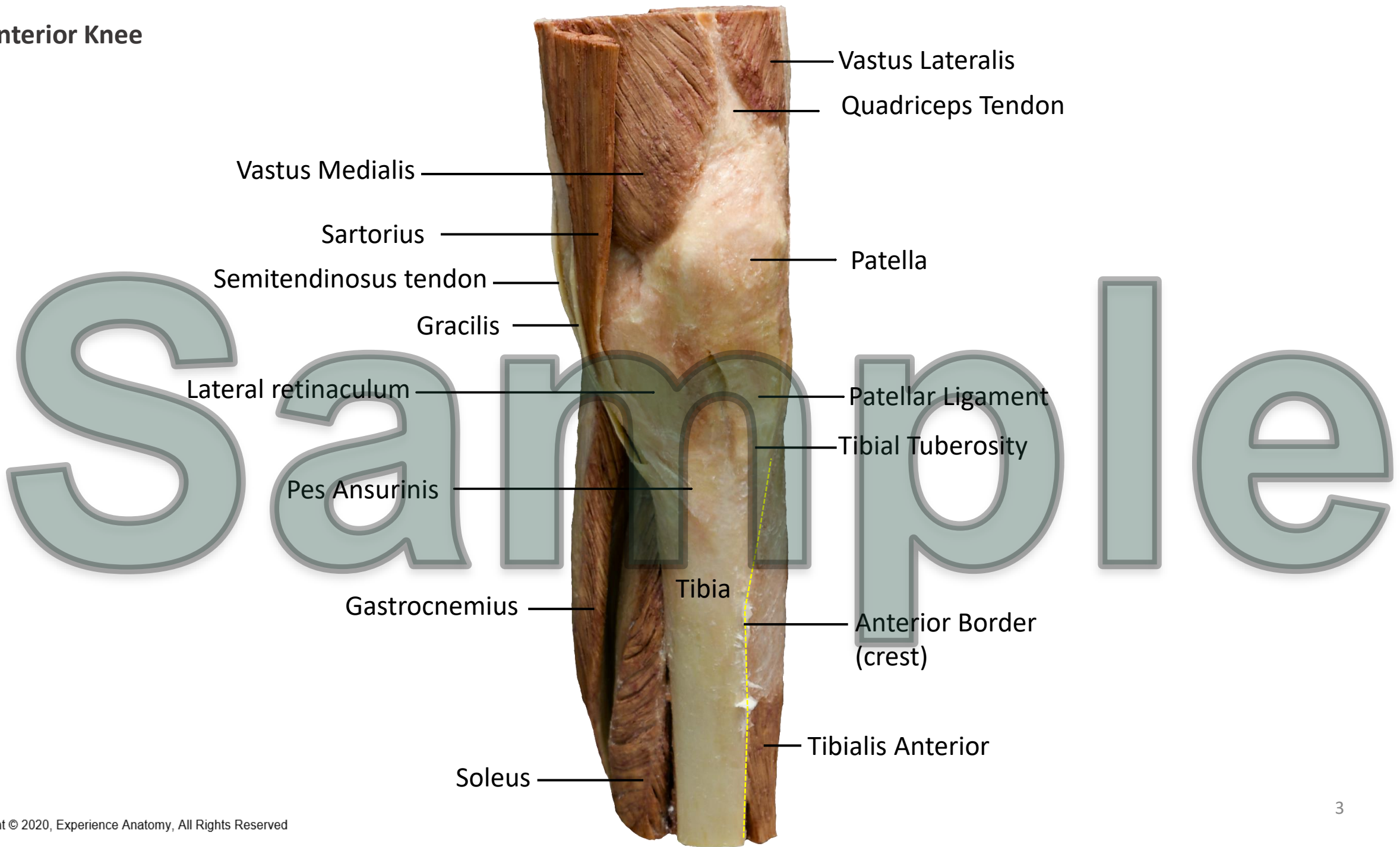

Vastus Lateralis
Quadriceps Tendon

Vastus Medialis

Sartorius

Semitendinosus tendon

Gracilis

Lateral retinaculum

Pes Ansurinis

Gastrocnemius

Soleus

Patella

Patellar Ligament

Tibial Tuberosity

Tibia

Anterior Border
(crest)

Tibialis Anterior

Anterior Shoulder



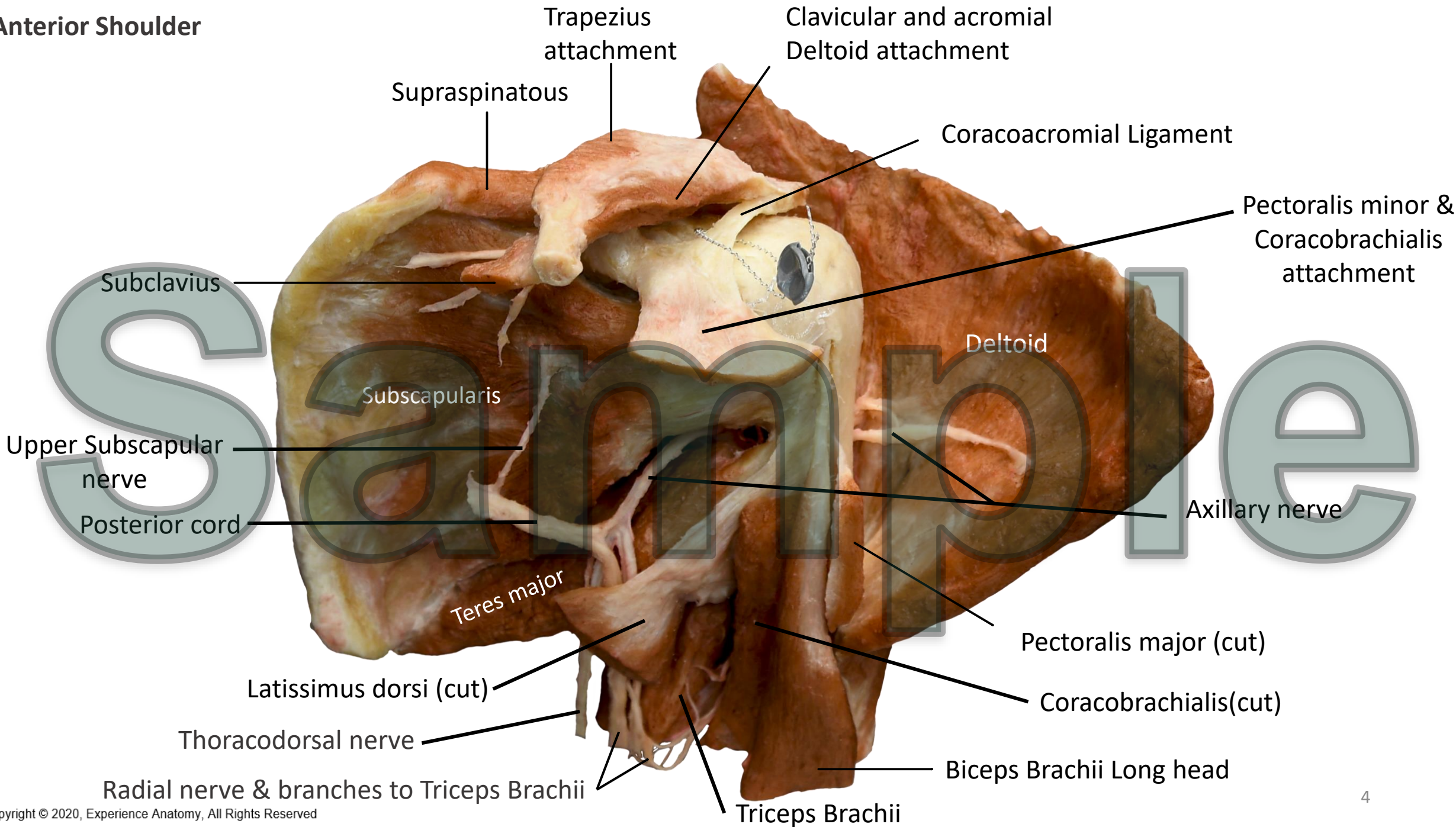

Dorsum of Hand



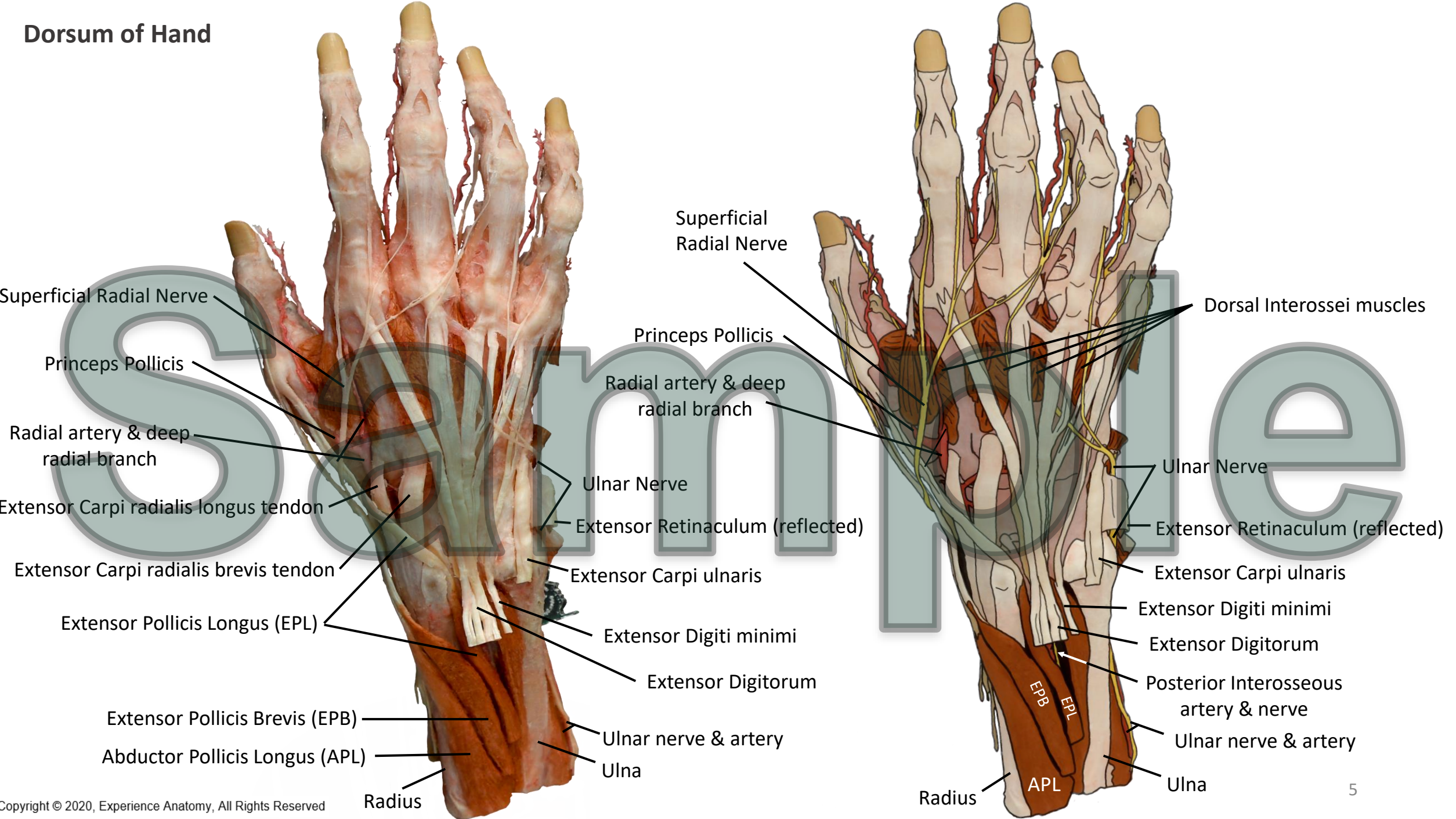

Anterior & Posterior Shoulder Joint



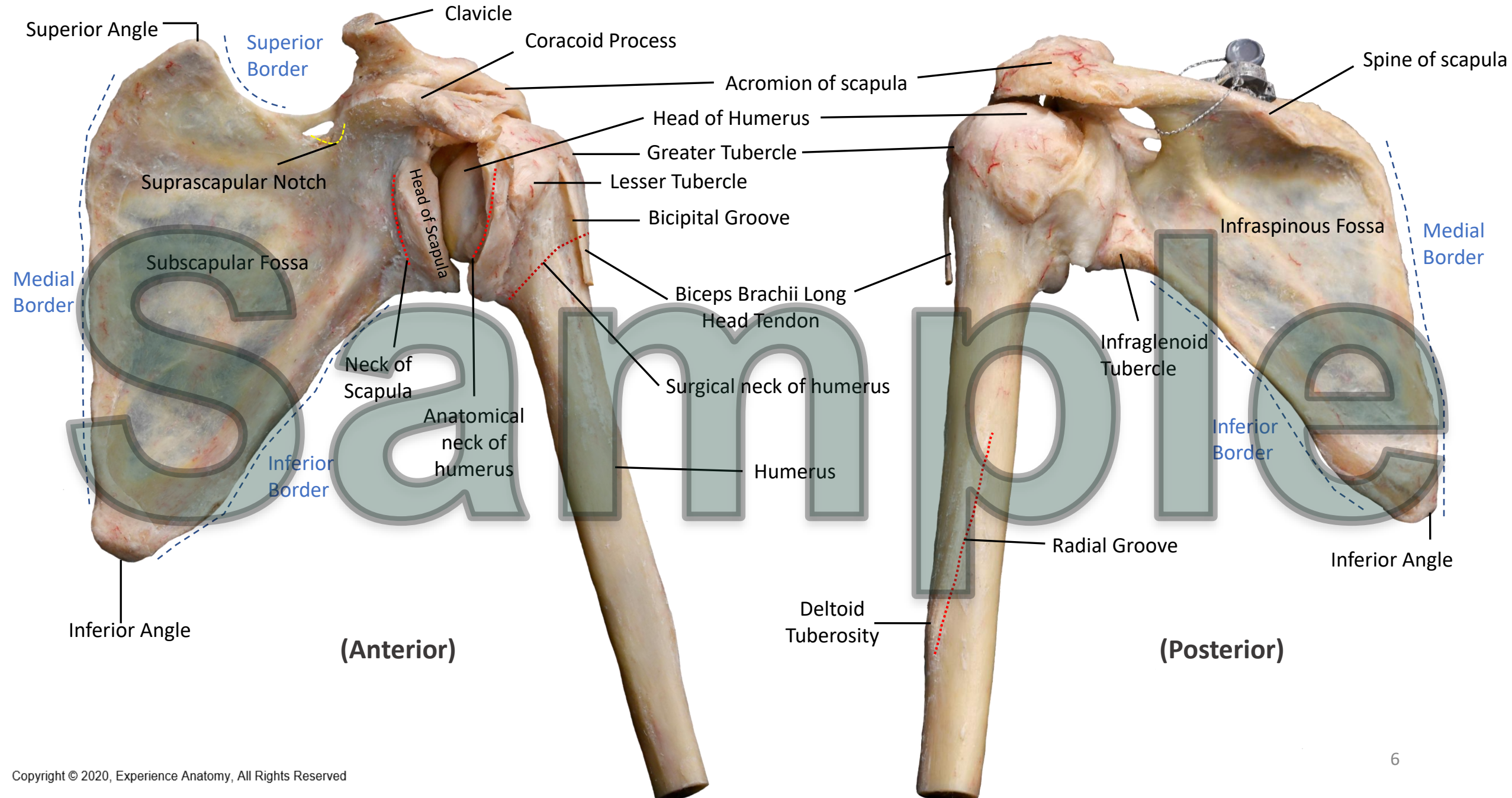

Femur Internal Structure

